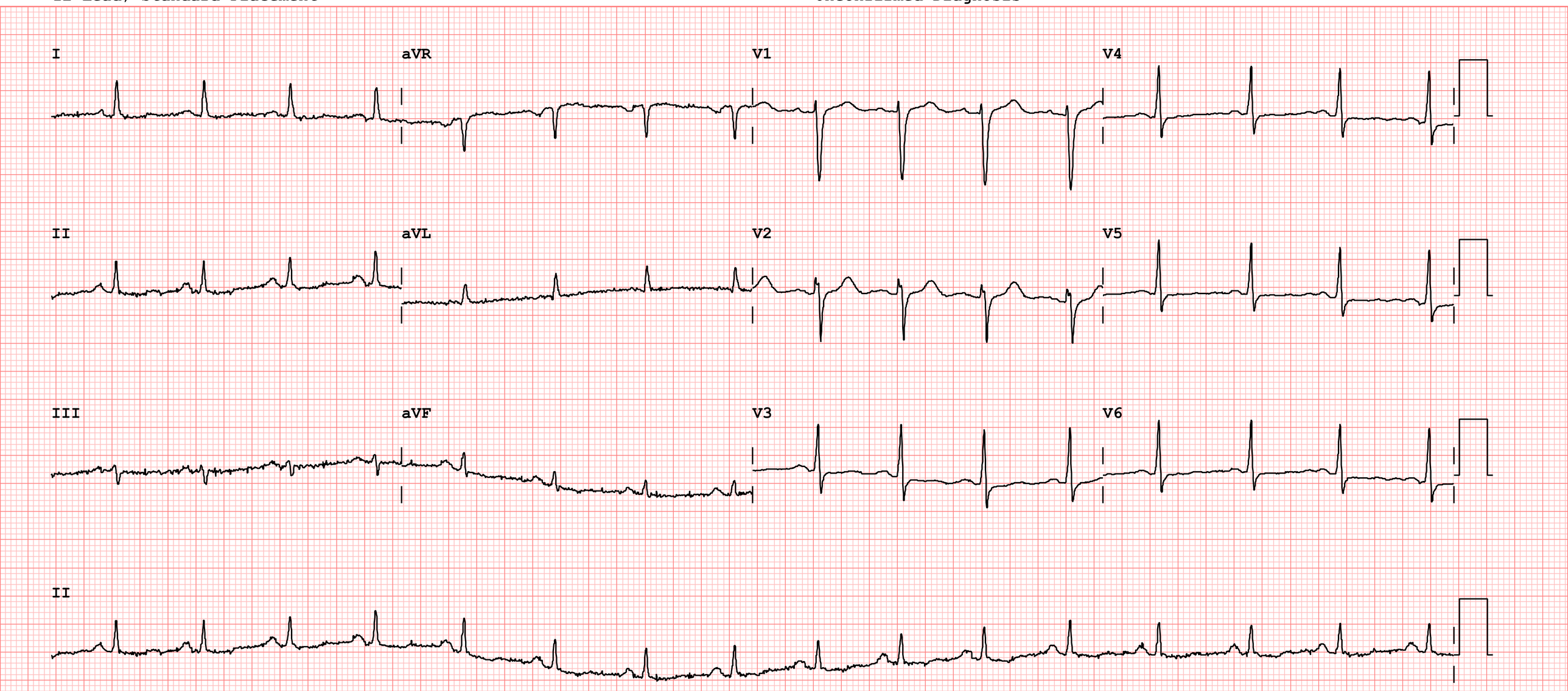
EDLA KAVITHA 05/08/2021 11:32:03

45 Years Female SRINIVASA HEART CENTRE,HNK,WGL.

Rate	96	. SINUS RHYTHM	normal P axis, V-rate 50- 99
RR	625	. BORDERLINE LOW VOLTAGE, EXTREMITY LEADS	all extremity leads <0.6mV
PR	149	. BORDERLINE REPOLARIZATION ABNORMALITY	ST dep & abnormal T
QRSD	57	. PROLONGED QT INTERVAL	QTc >510mS
QT	431		
QTcB	545		
QTcF	504		
--AXIS--			
P	61		
QRS	24		
T	265		

- ABNORMAL ECG -

12 Lead; Standard Placement Unconfirmed Diagnosis



Device: Speed: 25 mm/sec Limb: 10 mm/mV Chest: 10.0 mm/mV F 60~ 0.15-150 Hz 100B CL P?